

<sup>1</sup>University of Virginia, Charlottesville, Virginia, USA and <sup>2</sup>Instituto de Biología, UNAM, Cuernavaca, Mexico.  
E-mail: jfw8x@virginia.edu

#### REFERENCES

- Gomez-Munoz A (2004) Ceramide-1-phosphate: a novel regulator of cell activation. *FEBS Lett* 562:5-10
- Lee S, Lynch KR (2005) Brown recluse spider (*Loxosceles reclusa*) venom phospholipase D (PLD) generates lysophosphatidic acid (LPA). *Biochem J* 391:317-23
- Pettit BJ, Bielawska A, Spiegel S, Roddy P, Hannun YA, Chalfant CE (2003) Ceramide kinase mediates cytokine- and calcium ionophore-induced arachidonic acid release. *J Biol Chem* 278:38206-13
- Pettit BJ, Bielawska A, Subramanian P, Wijesinghe DS, Maceyka M, Leslie CC et al. (2004) Ceramide 1-phosphate is a direct activator of cytosolic phospholipase A2. *J Biol Chem* 279:11320-6
- van Meesteren LA, Frederiks F, Giepmans BN, Pedrosa MF, Billington SJ, Jost BH et al. (2004) Sphingomyelinase D target cellular lysophosphatidic acid receptors by hydrolyzing lysophosphatidylcholine. *J Biol Chem* 279:10833-6

## Epidermal Transglutaminase Deposits in Perilesional and Uninvolved Skin in Patients with Dermatitis Herpetiformis

*Journal of Investigative Dermatology* (2007) 127, 1268-1271. doi:10.1038/sj.jid.5700682; published online 4 January 2007

#### TO THE EDITOR

Dermatitis herpetiformis (DH) is a disease precipitated by ingestion of gluten and characterized by IgA deposits in the dermal papillae (Nicolas et al., 2003). Like celiac disease, DH is one presentation of gluten-sensitive enteropathy (Zane, 2005). In susceptible individuals, ingestion of gluten leads to elaboration of antibodies against gliadin and transglutaminase 2 (TG2) (Oxentenko and Murray, 2003; Alaedini and Green, 2005; Zane, 2005). TG2, one of nine homologous transglutaminases, is an autoantigen in celiac disease (Dieterich et al., 1997; Lorand and Graham, 2003). Serum antibodies against TG2 can be sensitive and specific for DH as well as celiac disease (Dieterich et al., 1999).

Sardy et al. (2002) hypothesized that an autoantigen related to TG2 could explain the presentation of DH and reported that epidermal transglutaminase (TG3) deposits with IgA in perilesional biopsies in patients with DH. IgA deposits can occur in regions that are not clinically involved (Fry et al., 1978; Zane et al., 1996). To confirm the involvement of TG3 in DH and to determine whether TG3 deposits are restricted to perilesional skin, we have raised a new goat antibody against human TG3.

In a series of nine DH patients with active disease, we compared direct

immunofluorescence (DIF) for IgA and TG3 in perilesional and uninvolved skin. We also compared serology for TG2 and TG3 and results from DIF for IgA and TG3 in the context of a gluten-free diet (GFD). The protocol was approved by our Institutional Review Board, patients consented in writing, and we adhered to the Declaration of Helsinki Principles. All patients had a diagnosis of DH established by skin biopsy showing granular IgA and had active disease. Adherence to GFD was reported by patients as strict or poor.

Serum was analyzed for IgA antibodies against TG2, TG3, and endomysium endomysial antibody (EMA). Semiquantitative detection of anti-TG2 and -TG3 were performed using ELISA (INOVA Diagnostics, San Diego, CA, and Immunodiagnostik AG, Bensheim, Germany). EMA were detected using indirect immunofluorescence on monkey esophagus (University of California at Davis) (Unsworth, 1996). Patient age, sex, family history, adherence to GFD, dapson use, and serologies for antibodies against TG2, TG3, and endomysium are represented in Table 1. Five patients reported strict adherence to a GFD. Among patients adhering to a strict GFD, four of five (80%) were negative by IgA ELISA for anti-TG2 antibodies and EMA. All four patients reporting poor GFD adherence had anti-TG2 antibodies and two of four were

positive by EMA. All five patients in the strict GFD group were seronegative for anti-TG3 antibodies and all four patients in the poor GFD group were positive. The two patients with negative EMA had the lowest values for anti-TG2.

#### Polyclonal TG3 antibody

Purified TG3 expressed from a baculovirus system was used to produce polyclonal antibodies in goats (Ahvazi and Steinert, 2003). Purified TG3 was a kind gift from Dr Bijan Ahazi. To confirm reactivity and specificity, Western blots were performed using the baculovirus-produced TG3 as well as separately cloned TG2 and TG3. Complementary DNAs for TG3 and TG2 were isolated by RT-PCR from human keratinocytes using primers published by Sardy et al., and were sequence confirmed. Complementary DNA was cloned in the Invitrogen pSecTag2/Hygro B vector, lysates were purified using a Ni<sup>2+</sup> column (Invitrogen, Carlsbad, CA, USA), electrophoresed, and transferred to nitrocellulose blots. IgG was prepared using a Protein G column. Western blots confirmed a high titer against both TG3 clones. Specificity was demonstrated by lack of reactivity against non-transfected human embryonic kidney lysate, recombinant TG2 (Figure 1), and serum and secretory (colostral) IgA (not shown). Further specificity was established by lack of reactivity on IIF when reacted with skin from three patients with linear IgA bullous dermatosis (Figure 2e and f), two with Henoch–

Abbreviations: DIF, direct immunofluorescence; DH, dermatitis herpetiformis; EMA, endomysial antibody; GFD, gluten-free diet; TG2, transglutaminase 2 or tissue transglutaminase; TG3, transglutaminase 3 or epidermal transglutaminase

Table 1. Patient characteristics and serology

Patient	Sex	Age	FHx	GFD	Dapsone	Anti TG2- IgA units	IgA-EMA titer	IgA anti- TG3
DH1	M	61	No	Strict	No	6	0	6
DH2	F	28	No	Strict	No	6	0	5
DH3	F	54	Yes	Strict	100 mg	7	0	5
DH4	M	29	No	Strict	200 mg	11	0	3
DH5	M	72	Yes	Strict	25 mg	67	1:80	14
DH6	M	82	Yes	Poor	No	25	0	37
DH7	M	61	No	Poor	25 mg	36	0	20
DH8	F	54	Yes	Poor	200 mg	122	1:1280	20
DH9	M	66	No	Poor	No	>192	1:1280	42

EMA, endomysial antibody; F, female; GFD, gluten-free diet; M, male.

\*All patients taking dapsone stopped medication for 48–72 hours before biopsy and evaluation.

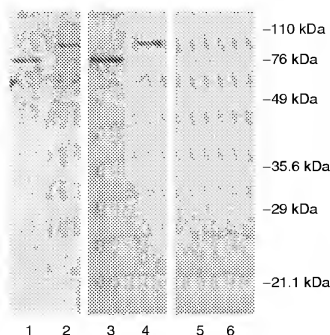

Figure 1 Coomassie-stained polyacrylamide gel (lanes 1–2) and Western Immunoblot (lanes 3–6) demonstrating reactivity of goat antisera with TG3. Baculovirus produced TG3 from the NIH and TG3 expressed in human embryonic kidney cells and eluted from a denaturing column were used as substrate and 300 ng loaded as follows: (1) NIH TG3, (2) human embryonic kidney TG3, (3) NIH TG3, (4) human embryonic kidney TG3, (5) NIH TG3, and (6) human embryonic kidney TG3. Lanes 3 and 4 are stained with an IgG-fraction of goat anti-TG3 at 1:300 and lanes 5 and 6 are stained with preimmune goat sera (IgG-fraction).

Shönlein purpura and human tonsil (not shown).

#### DIF

Sites of biopsy were chosen as non-erythematous skin adjacent to lesions (perilesional) and uninvolved skin 5 cm away. Four sections of each biopsy specimen were incubated with sheep anti-IgA FITC (1:40), goat IgG anti-TG3 (1:50), or preimmune goat IgG (1:50) for 30–60 minutes and washed. Anti-TG3 and preimmune control slides were incubated with FITC swine anti-goat IgG antibody (1:100) for 30 min-

utes before washing again. A single-blinded observer (J.J.Z.) graded all specimens by a semiquantitative scale (0–3+) (Zone *et al.*, 1996). Table 2 shows semiquantitative immunofluorescence values assigned to specimens from each of the nine patients. Typical staining patterns are shown in Figure 1a–d. All patients had granular deposits of IgA in the dermal papillae. Eight of nine had overlapping deposits of TG3. Only one specimen revealed IgA and TG3 deposition in vessel walls in the papillary dermis. TG3 showed staining of variable intensity of the upper layers

of the epidermis, shown in Figure 1d. No IgA or TG3 were seen in any specimen within the stratum basale.

IgA DIF was more intense than TG3 in 13 of 18 specimens and equivalent in the remaining five. IgA and TG3 DIF were greater with poor GFD adherence. The only patient negative for TG3 was on a strict GFD and had sparse IgA in perilesional skin only. All five specimens from control subjects were negative for IgA and TG3 immunofluorescence, and the three LABD and two HSP patients were positive for IgA but negative for TG3.

Patients with DH have TG3 in the papillary dermis overlapping with the deposits of IgA. Using a new antibody raised in goat with specificity confirmed using a separately cloned recombinant protein, we have confirmed findings of Sardy *et al.* suggesting TG3 is the autoantigen of DH. We also found TG3 deposits in uninvolved skin at least 5 cm away from lesions suggesting that factors beyond these complexes are necessary for DH eruptions.

IgA deposits were seen in all specimens where TG3 was found, suggesting TG3 is bound by autoantibodies as the mechanism of deposition. TG3 was not been found in the dermis in the absence of IgA. The intensity of IgA by DIF roughly correlated with the intensity of staining for TG3.

As TG3 is strongly expressed in the upper epidermis (Sardy *et al.*, 2002), it is reasonable to suspect that in regions of trauma, it may be released from the epidermal keratinocytes and diffuse through the basement membrane. Circulating autoantibodies could then bind this antigen and form characteristic deposits. An alternate explanation involves circulating immune complexes that deposit at the dermoepidermal junction (Sardy *et al.*, 2002; Preisz *et al.*, 2005), although we saw only one such involved vessel. Prior reports demonstrated IgA nephropathy in DH patients (Helin *et al.*, 1983; Reunala *et al.*, 1983). Although circulating complexes could cause this pattern, such deposits could also result from a reaction against kidney TG3 (Sardy *et al.*, 2002).

Reported sensitivity of anti-TG2 ELISA and EMA for DH has varied (Chor-

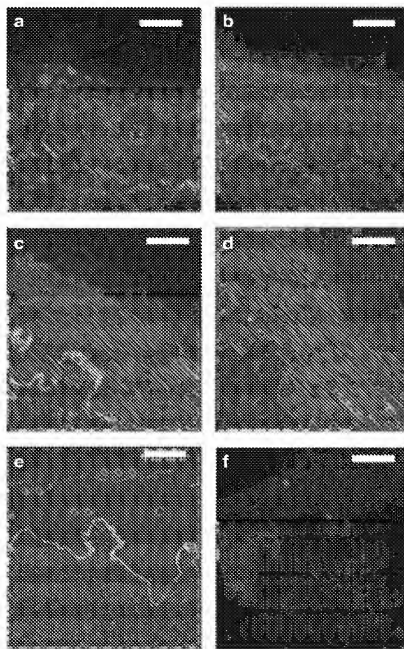

Figure 2. DIF in for IgA and TG3. (a-d) Specimens are from patient DH5. (a) Uninvolved skin showing 2+ DIF for IgA. (b) Uninvolved skin showing 1+ DIF for TG3. (c) Perilesional skin showing 3+ DIF for IgA. (d) Perilesional skin showing 2+ granular DIF by TG3 and some staining of the stratum corneum. (e, f) Specimens from a single biopsy of an LABD patient, although not adjacent cuts. (e) DIF for IgA showing a linear pattern. (f) No reaction with anti-TG3. Bar = 0.05 mm.

Table 2. Semiquantitative DIF for perilesional and uninvolved skin biopsies

Patient	Perilesional			Uninvolved		
	IgA	Tg3	Neg	IgA	Tg3	Neg
DH1	2+DP	1+DP	0	2+DP	1+DP	0
DH2	1+DP	0	0	0	0	0
DH3	2+DP, DD	1+DP, DD	0	2+DP, DD	1+DD	0
DH4	1+DP	1+DP	0	1+BM, VW	1+BM, VW	0
DH5	3-DP continuous	2+DP continuous	0	2+DP, DD	1+DP, DD	0
DH6	3-DP continuous	2+DP	0	2+DP continuous	1+DP	0
DH7	2+DP	1+DP	0	1+DP	1+DP	0
DH8	2+DP	1+DP	0	1+DP	1+DP	0
DH9	3+DP continuous	2+DP continuous	0	3+DP	2+DP	0

BM, basement membrane; DD, deep dermis, DIF, direct immunofluorescence; DP, dermal papillae, VW, vessel walls.

zelski *et al.*, 1986; Reunala *et al.*, 1987; Volta *et al.*, 1992; Koop *et al.*, 2000; Sardy *et al.*, 2000). Studies correlate positive serology with more severe intestinal damage (Volta *et al.*, 1992) and seronegativity with adherence to GFD (Peters and McEvoy, 1989; Volta *et al.*, 1992). Serology by IgA ELISA for anti-TG3 and TG2 antibodies correlated with adherence to GFD. Interestingly, EMA did not correlate tightly with TG3 or TG2 (Table 1). Mean DIF was greater for IgA and TG3 in patients seropositive for anti-TG2 and TG3 antibodies and reporting poor adherence to GFD, but a definitive relationship between serology and immune complex deposition cannot be established from this small patient series.

#### CONFLICT OF INTEREST

The authors state no conflict of interest.

#### ACKNOWLEDGMENTS

We thank patients for participating in this study, Dr Kristin Leiferman and Marjorie Campbell from the immunodermatology laboratory at the University of Utah for technical assistance, and Wyatt Horsley for assistance with biopsies. This work was supported by NIH Grant DK50678 to SN, a Dermatology Foundation grant to CMH.

Matthew R. Donaldson<sup>1</sup>, John J. Zane<sup>1</sup>, Linda A. Schmidt<sup>1,2</sup>, Ted B. Taylor<sup>1</sup>, Susan L. Neuhausen<sup>1</sup>, Christopher M. Hull<sup>1</sup>, Laurence J. Meyer<sup>1,2</sup>

<sup>1</sup>Department of Dermatology, University of Utah, Utah, USA; <sup>2</sup>Veterans Administration Medical Center, Salt Lake City, Utah, USA and

<sup>3</sup>Division of Epidemiology, Department of Medicine, University of California, Irvine, California, USA

E-mail: meyer@derm.med.utah.edu

#### REFERENCES

- Ahvazi B, Steinert PM (2003) A model for the reaction mechanism of the transglutaminase 3 enzyme. *Exp Mol Med* 35:228-42
- Alaieini A, Green PH (2005) Narrative review: celiac disease: understanding a complex autoimmune disorder. *Ann Intern Med* 142:289-98
- Chorzelski TP, Jablonska S, Chadzynska M, Maciejowska E, Sulej J (1986) IgA endomysium antibody in children with dermatitis herpetiformis treated with gluten-free diet. *Pediatr Dermatol* 3:291-4
- Dieterich W, Ehnis T, Bauer M, Donner P, Volta U, Riecken EO *et al.* (1997) Identification of tissue transglutaminase as the auto-antigen of celiac disease. *Nat Med* 3:797-801
- Dieterich W, Laag E, Bruckner-Tuderman L, Reunala T, Karpatis S, Zagoni T *et al.* (1999)

- Antibodies to tissue transglutaminase as serologic markers in patients with dermatitis herpetiformis. *J Invest Dermatol* 113: 133-6
- Fry L, Haffenden G, Wojnarowska F, Thompson BR, Seah PP (1978) IgA and C3 complement in the uninvolved skin in dermatitis herpetiformis after gluten withdrawal. *Br J Dermatol* 99:31-7
- Helin H, Mustonen J, Reunala T, Pasternack A (1983) IgA nephropathy associated with celiac disease and dermatitis herpetiformis. *Arch Pathol Lab Med* 107:324-7
- Koop I, Ilchmann R, Izzi L, Adragna A, Koop H, Barthelmes H (2000) Detection of autoantibodies against tissue transglutaminase in patients with celiac disease and dermatitis herpetiformis. *Am J Gastroenterol* 95:2009-14
- Lorand I, Graham RM (2003) Transglutaminases: crosslinking enzymes with pleiotropic functions. *Nat Rev Mol Cell Biol* 4:140-56
- Nicolas ME, Krause PK, Gibson LE, Murray JA (2003) Dermatitis herpetiformis. *Int J Dermatol* 42:588-600
- Oxenienko AS, Murray JA (2003) Celiac disease and dermatitis herpetiformis: the spectrum of gluten-sensitive enteropathy. *Int J Dermatol* 42:583-7
- Peters MS, McEvoy MT (1989) IgA antiendomysial antibodies in dermatitis herpetiformis. *J Am Acad Dermatol* 21:1225-31
- Preis K, Sardy M, Horvath A, Karpati S (2005) Immunoglobulin, complement and epidermal transglutaminase deposition in the cutaneous vessels in dermatitis herpetiformis. *J Eur Acad Dermatol Venerol* 19:74-9
- Reunala T, Chorzelski TP, Viander M, Sulej J, Vainio E, Kumar V et al. (1987) IgA antiendomysial antibodies in dermatitis herpetiformis: correlation with jejunal morphology, gluten-free diet and anti-gluten antibodies. *Br J Dermatol* 117:185-91
- Reunala T, Helin H, Pasternack A, Linder E, Kalimo K (1983) Renal involvement and circulating immune complexes in dermatitis herpetiformis. *J Am Acad Dermatol* 9:219-23
- Sardy M, Karpati S, Merkl B, Paulsson M, Smyth N (2002) Epidermal transglutaminase (TGase 3) is the autoantigen of dermatitis herpetiformis. *J Exp Med* 195:747-57
- Sardy M, Karpati S, Peterfy F, Rasky K, Tomsits E, Zagoni T et al. (2000) Comparison of a tissue transglutaminase ELISA with the endomysium antibody test in the diagnosis of gluten-sensitive enteropathy. *Z Gastroenterol* 38:357-64
- Unsworth DJ (1996) ACP Broadsheet No 149: September 1996. Serological diagnosis of gluten sensitive enteropathy. *J Pathol* 149:704-11
- Volta U, Molinaro N, De Franchis R, Forzenigo L, Landoni M, Fratangelo D et al. (1992) Correlation between IgA antiendomysial antibodies and subtotal villous atrophy in dermatitis herpetiformis. *J Clin Gastroenterol* 14:298-301
- Zone JJ (2005) Skin manifestations of celiac disease. *Gastroenterology* 128(4 Suppl 1): S87-91
- Zone JJ, Meyer LJ, Petersen MJ (1996) Deposition of granular IgA relative to clinical lesions in dermatitis herpetiformis. *Arch Dermatol* 132:912-8

## Regulation of IL-13 receptors in Human Keratinocytes

*Journal of Investigative Dermatology* (2007) 127, 1271-1274. doi:10.1038/sj.jid.5700687; published online 18 January 2007

### TO THE EDITOR

The pathophysiological features of chronic inflammatory skin diseases such as allergic contact dermatitis and atopic dermatitis are characterized by the infiltration of a large number of inflammatory cells, particularly Th2 lymphocytes (producing IL-13 and/or IL-4 in acute lesions) and Th1 lymphocytes (producing IFN- $\gamma$  in chronic lesions) (Leung et al., 2004). The presence of IL-13-positive cells in acute lesions of atopic dermatitis (Hamid et al., 1996) and the importance of IL-13, independent of IL-4 in generation of Th2 immune response in skin compartment has been described.

In human primary keratinocytes (KCs), IL-13 interacts with two different receptors: one is the IL-4 type II receptor complex (IL-4R $\alpha$  and IL-13R $\alpha$ 1) and the other is high-affinity IL-13R $\alpha$ 2. IL-13R $\alpha$ 1 is expressed on nearly all cells including KCs except

on T cells and signals via JAK/signal transducer and activator of transcription (STAT) pathways (Hershey, 2003). IL-13R $\alpha$ 2 interacts with IL-13 but not with IL-4 and has been suggested to function as a decoy receptor because the cytoplasmic region of IL-13R $\alpha$ 2 does not have a signaling motif or JAK/STAT binding sequence (Kawakami et al., 2001). However, it has recently been suggested that IL-13R $\alpha$ 2 might also be involved in IL-13 signaling via AP-1 (Fichtner-Feigl et al., 2006). Nevertheless, very little is known about the expression and mechanism regulating the expression of IL-13R $\alpha$ 1 and IL-13R $\alpha$ 2 on KCs. With this study, we examine how cytokines involved in inflammatory skin diseases can influence the IL-13 responses of KCs by modulating the expression of IL-13R $\alpha$ 1 and IL-13R $\alpha$ 2.

To get insight into the cytokine regulation of IL-13R $\alpha$ 1 expression on

KCs, we analyzed surface expression by flow cytometry using specific mAbs. In all experiments, there was a surface expression of IL-13R $\alpha$ 1 detectable on KCs (Figure 1a). We used several cytokines such as transforming growth factor (TGF)- $\beta$ 1 (0.1–10 ng/ml) and IL-1 $\beta$ , TNF- $\alpha$ , IFN- $\gamma$ , IL-4, GM-CSF, and IL-13 at 10 ng/ml to demonstrate the modulation of IL-13R $\alpha$ 1 on KCs. As depicted in Figure 1a, TGF- $\beta$ 1 (1 ng/ml) upregulated the expression of IL-13R $\alpha$ 1 significantly (mean fluorescence intensity  $\pm$  SEM in unstimulated; 10.93  $\pm$  1.7 and TGF- $\beta$ 1; 14.72  $\pm$  2.4,  $P = 0.002$ , paired  $t$ -test,  $n = 7$ ). TGF- $\beta$ 1 at 0.1 and 10 ng/ml concentrations also induced IL-13R $\alpha$ 1 on KCs significantly (data not shown). However, IL-1 $\beta$ , TNF- $\alpha$ , GM-CSF, IL-4, and IFN- $\gamma$  did not show significant effects on the modulation of IL-13R $\alpha$ 1 expression (data not shown). Previously, IFN- $\gamma$  (100 ng/ml) and IL-13 (100 ng/ml) have been described to upregulate IL-13R $\alpha$ 1 at messenger RNA level (Wongpiyabovorn et al., 2003). We could not observe modulation of IL-